Quick looks
community
total
exam

OSVT



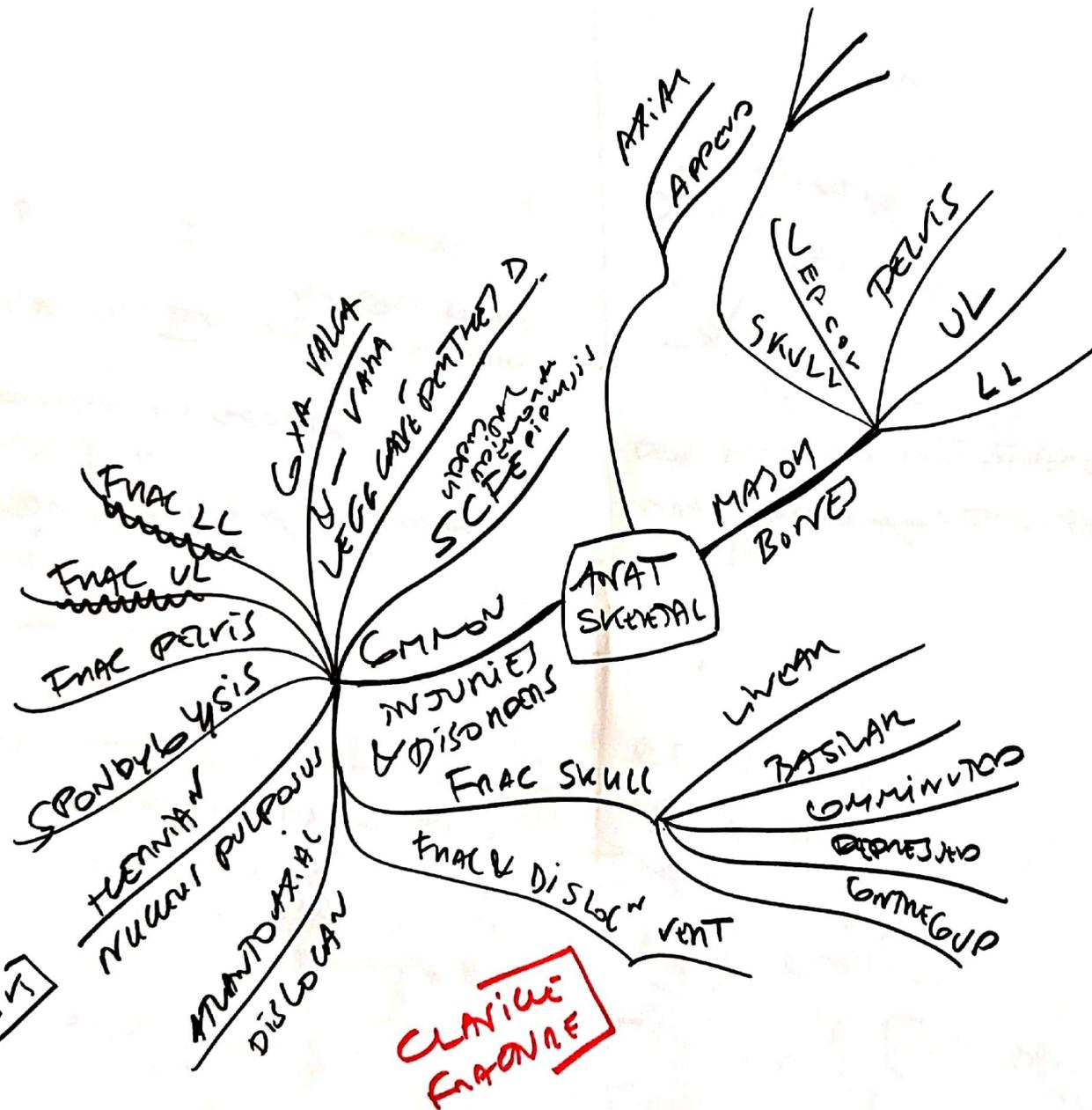

CLINICAL
FRAGNAE





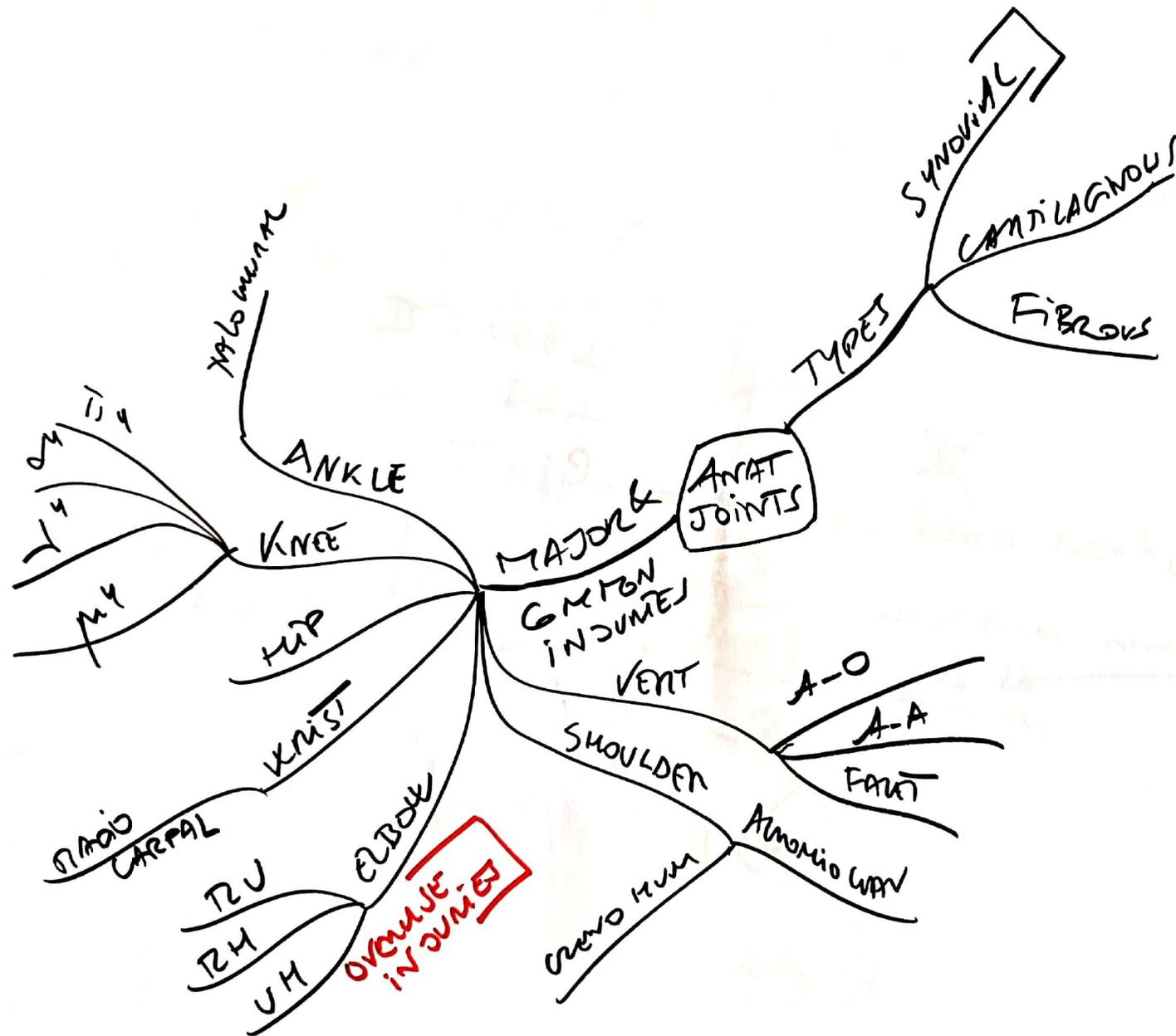

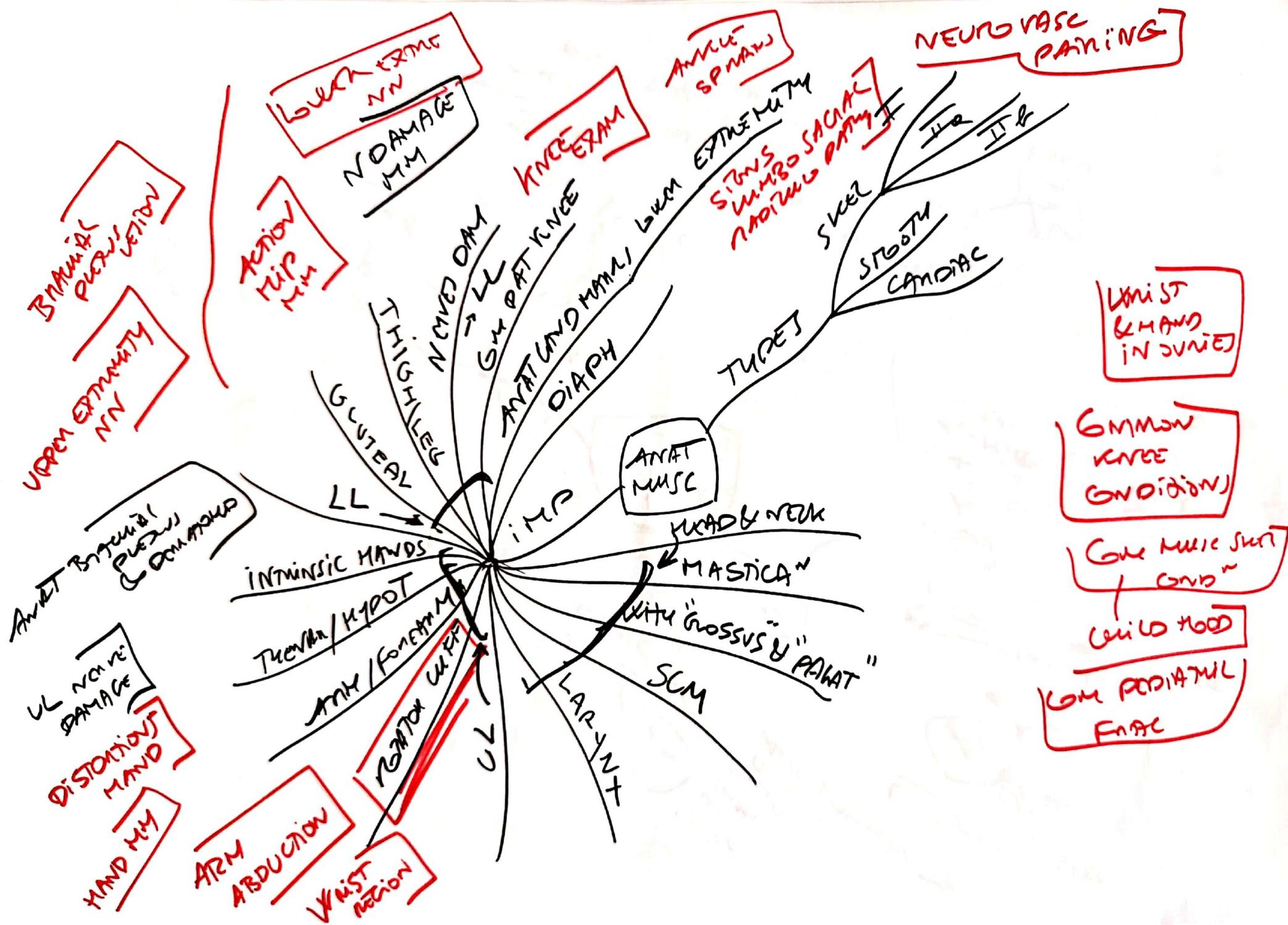

MOLECULAR
EVENTS
IN SM
CONTRACT

PROPRIO
CEPTORS

ECC

SMOOTH

PHYSIO
MUSCLES

SKELE

SM MAP

OVERVIEW

E-C COUPLING

THIN
TUBULE
SM

MYOFIBRIL
& ECC

MYOFIBRIL

MOTOMION
ACTION
POST
TO THE
CONTRACT

TRUNK
& TRUNK
SARCOMERE

TYPES SKELE M FIBRIL
SKELE M ADAPTATION

VASCULAR
SM CONTRACT
& ADAPT

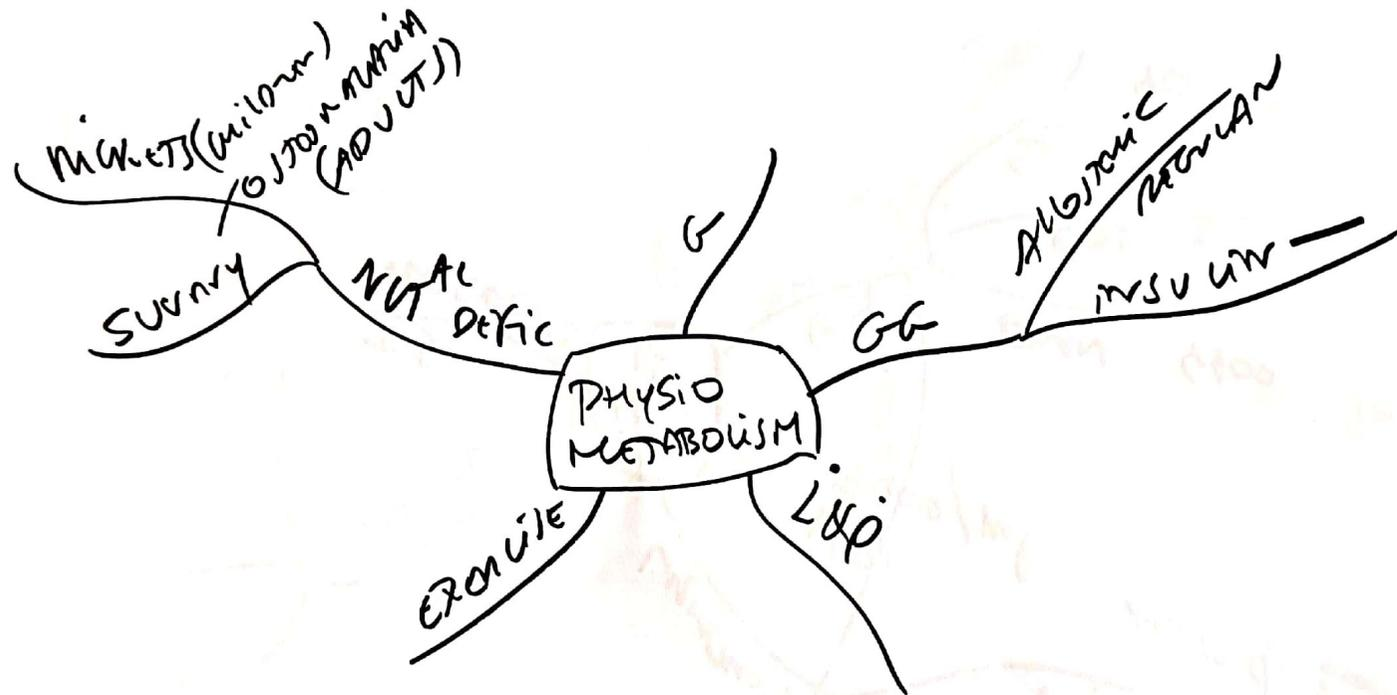

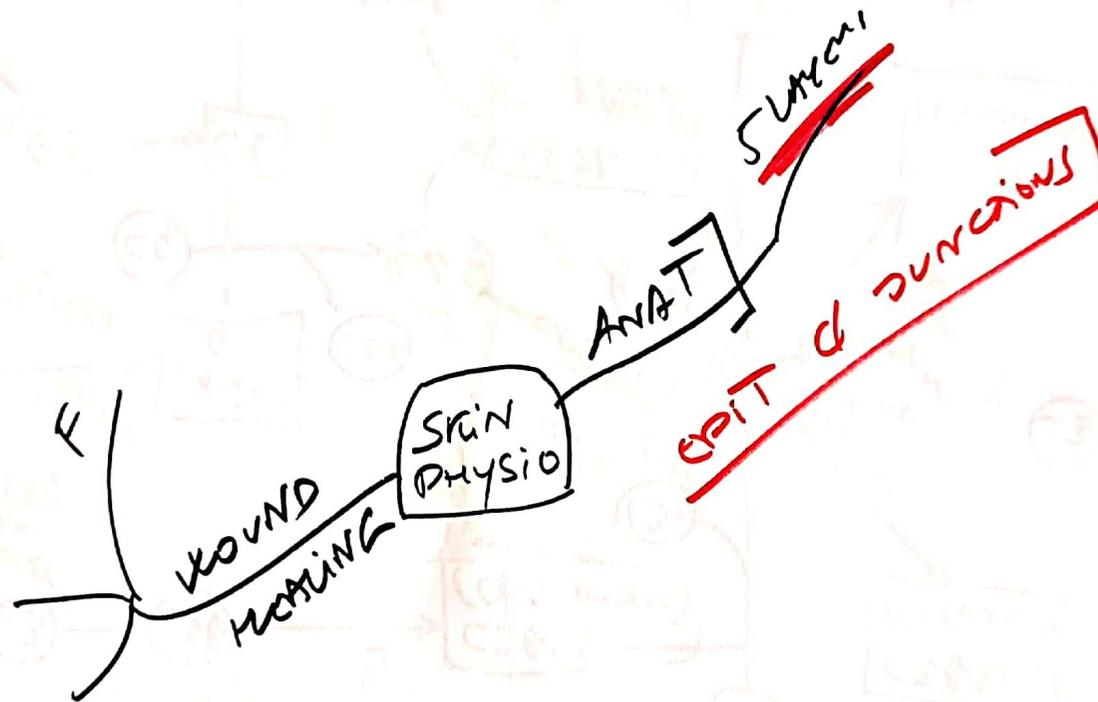

IMP
LABORATORY
VALUES

management
& control

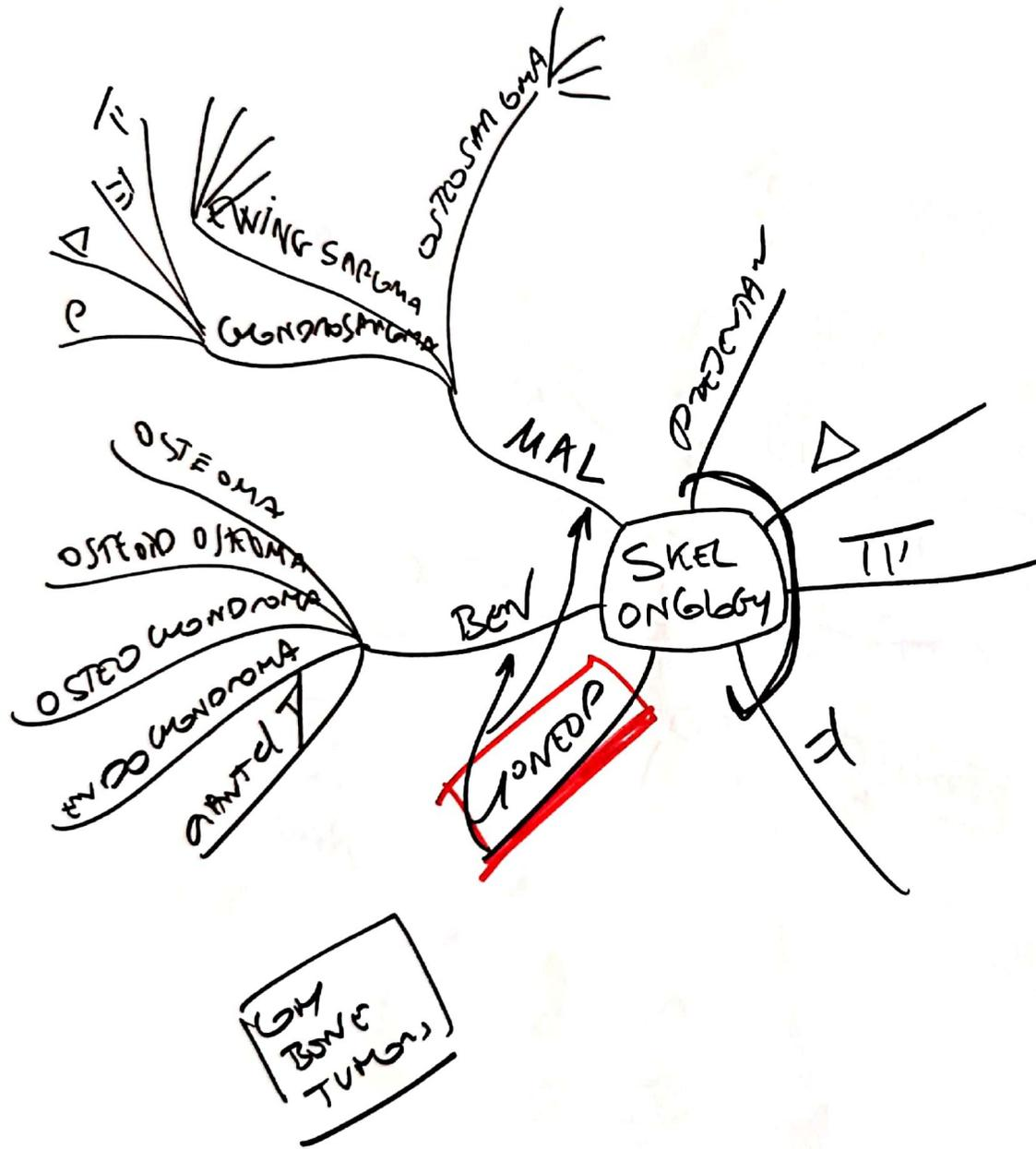

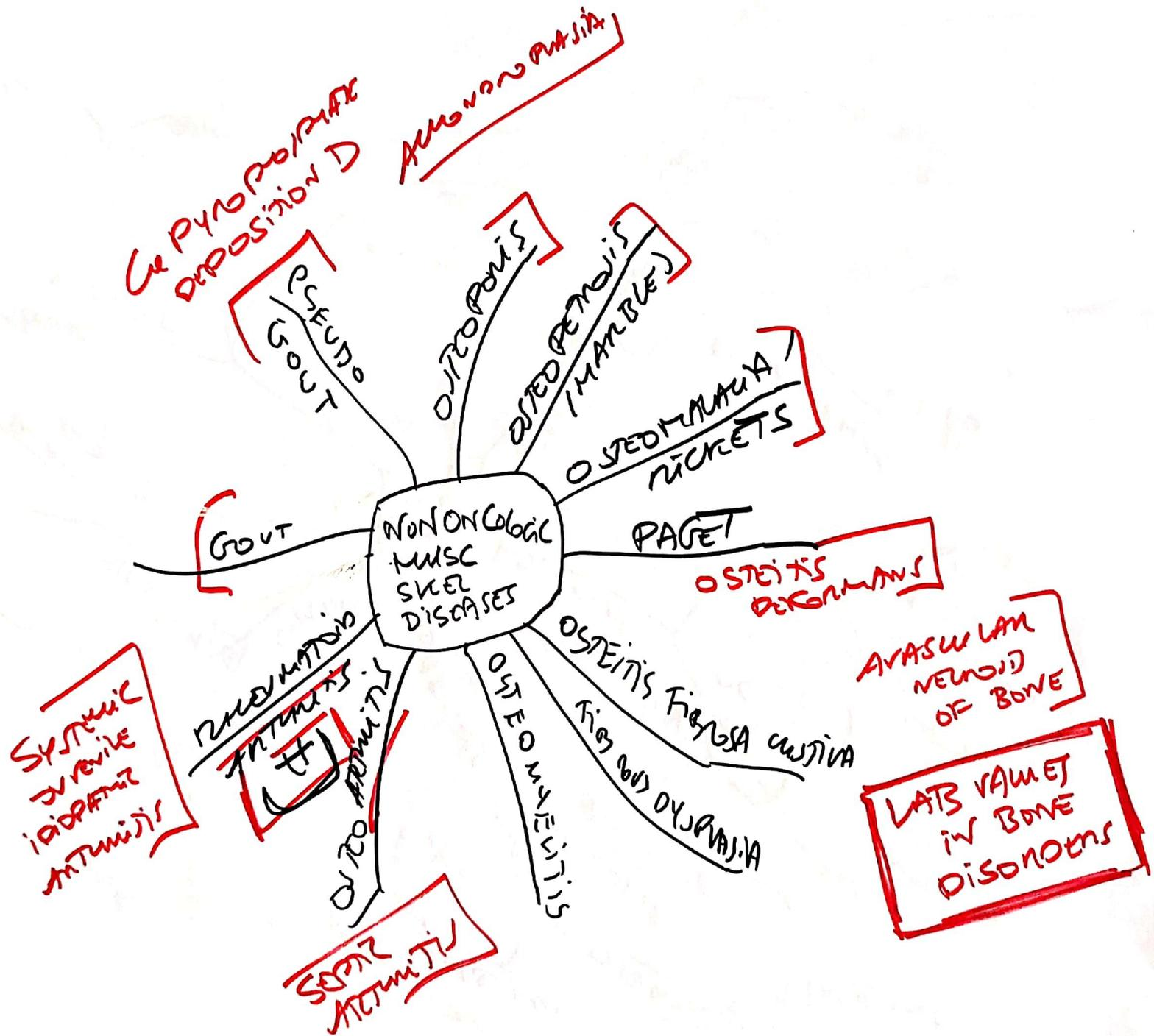

RAYNAUD
NMJ DISEASE

MYOSITIS
OSSIFICATION

POLYMYALGIA
RAUMATICA
FERRO MYALGIA



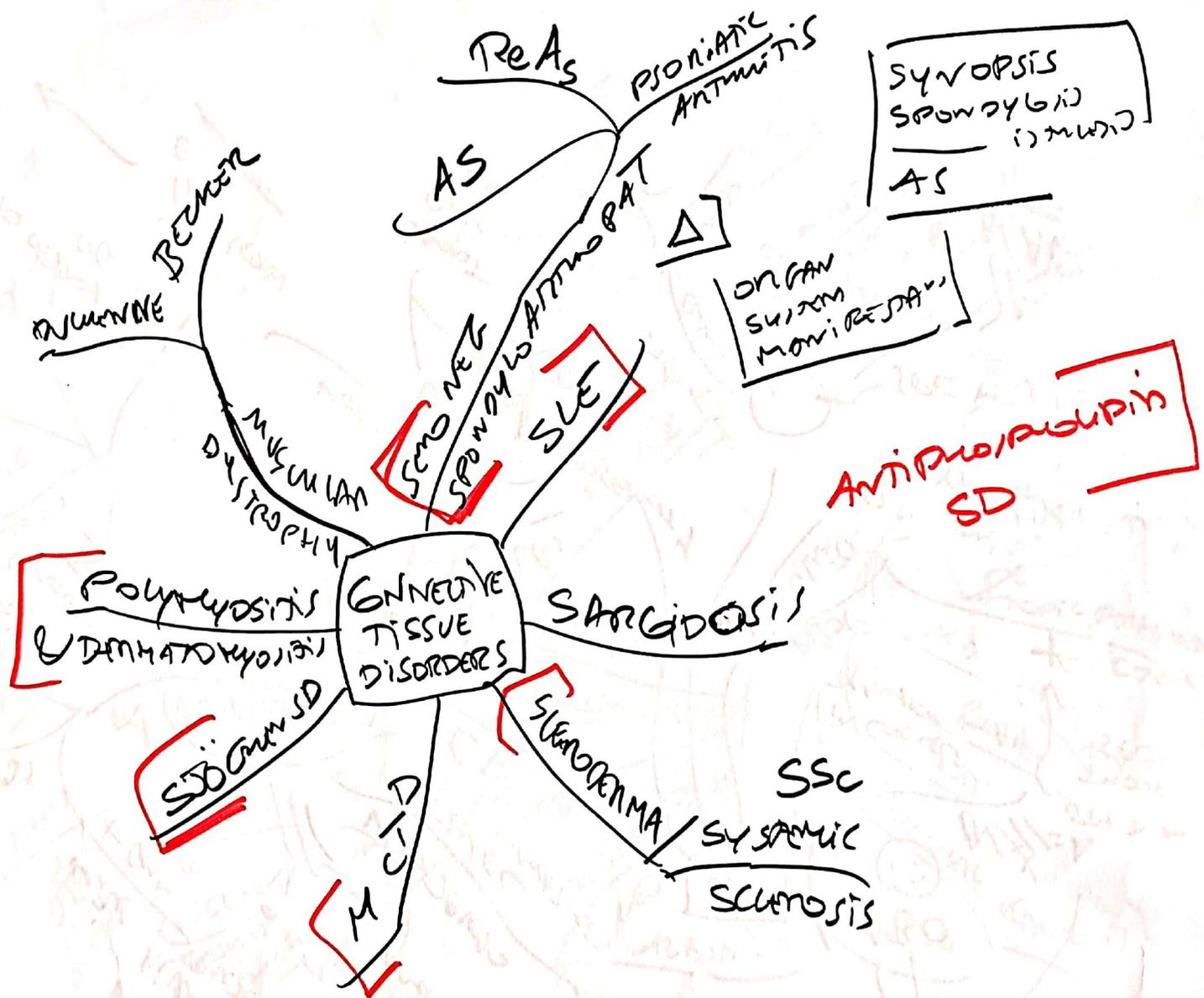

PULE 911
BURN CLASSIFIKAS

60% EXTREMITY ULLOR

VASCULUM TUMOR



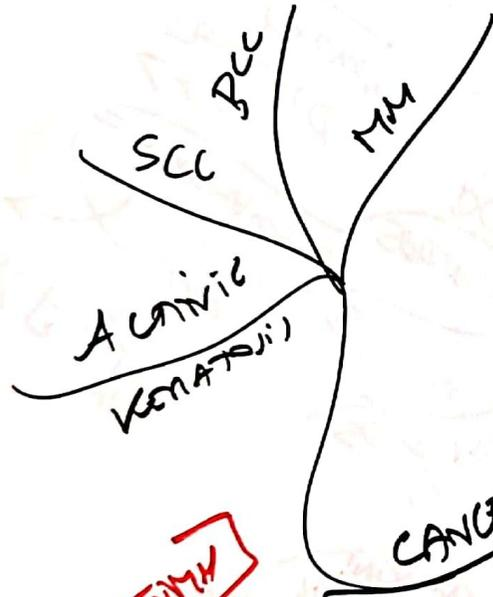

MAMOGRAFI TENNY
MICROGPIK

DERMATO-LOGY

DERMATOLOGY

MISE

DISORDERS & DERMATITIS

ACTINOID
WIGRIKAW
LILIKAW PIRAWU
PITURAWIJI
TOIPA

COMMON AUNE

- Anger
- CONTACT DERMATITIS
- ATOPIC DERMATITIS (ECZEMA)
- MORPHIL NEVUS
- ROJAWA
- SERANIL KENAKOII
- URTICARIA

AUTOIMMUN

PERMIGU
VUKGAW
EMITAW
KULAWISAW
DERMATITIS
KAMPENAWIS
BUSAW
PERMIGAW

BUTAW
Other

60%

STAPA SS/D
NEURONINA
RASITIS
IMPETIG
CELUMI

VENNIN
IFCOU

PIGMENTATION

ALBINISM
MELASMA
VITILIGO

SERANIL DERMATITIS

GM ST
& ANOINGS
in HIGH YIELD
VASCULITIDES



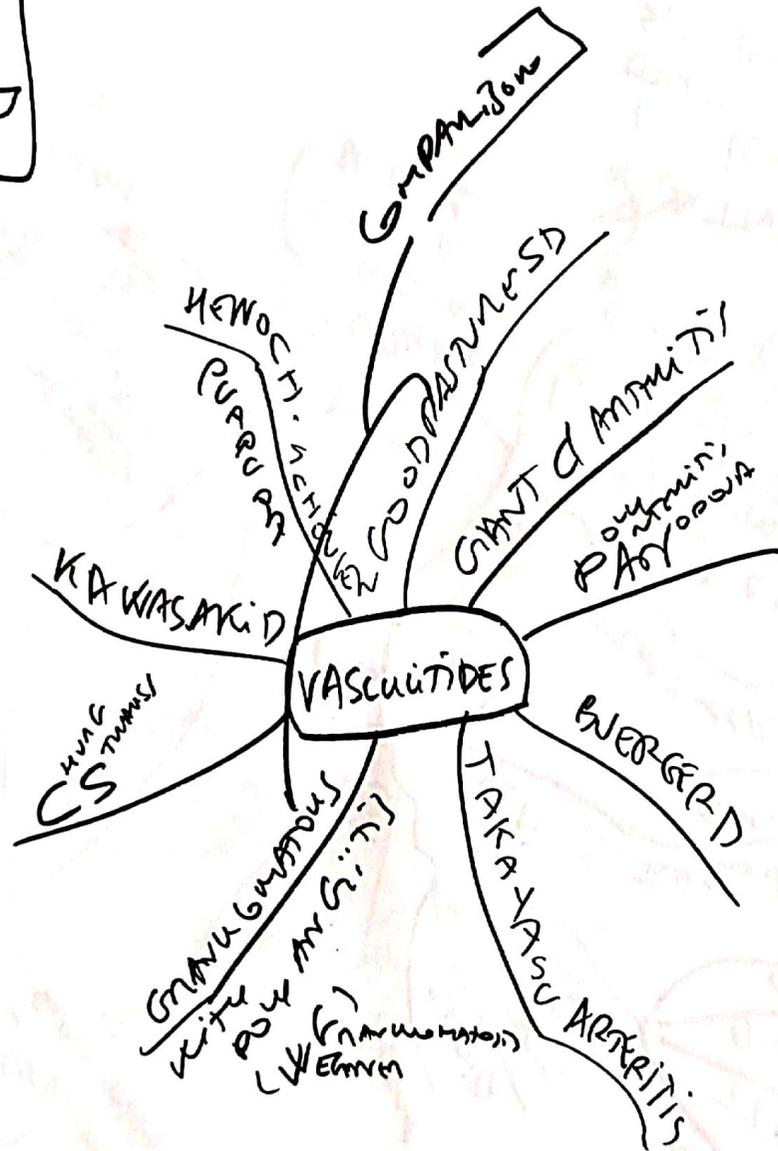

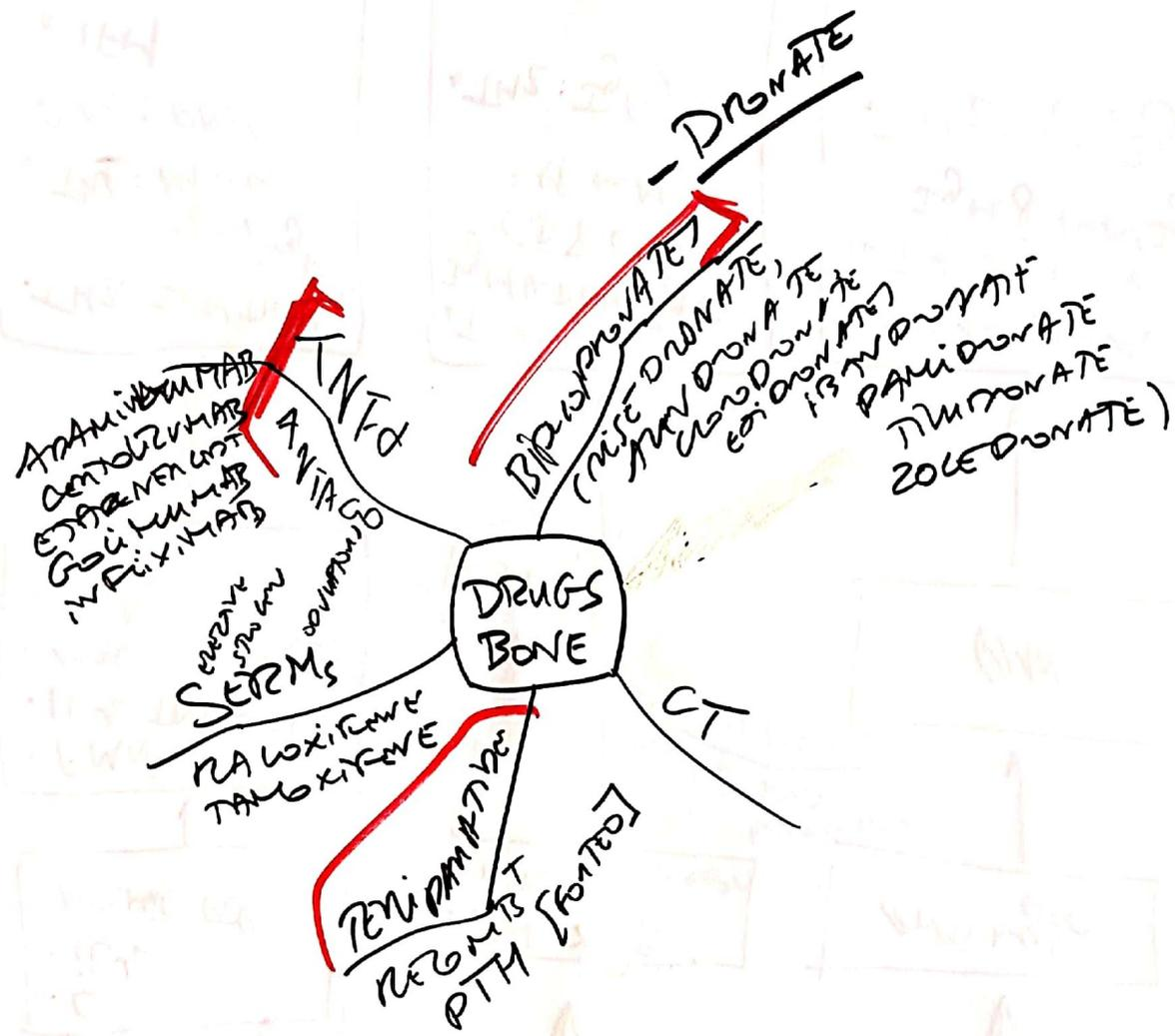

PHARMACOLOGICAL INTERVENTION IN GOUT





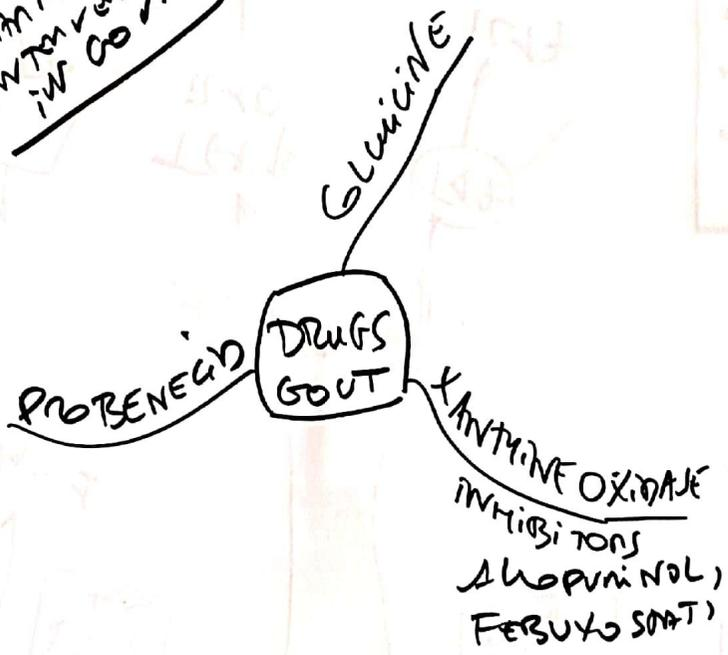

COX INHIBITORS



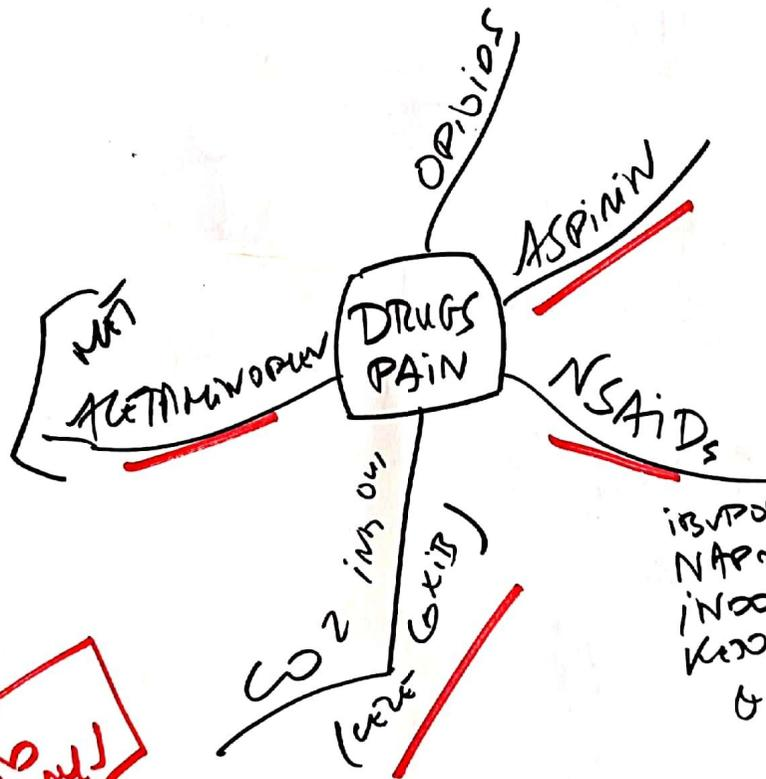

ANALGIC PATHWAY

MEDIATION DERIVED FROM ANALGIC ACID